MYCOSIS FUNGOIDES – CASE REPORT AND SHORT OVERVIEW OF THE LITERATURE

ANDRZEJ MARSZAŁEK^{1,2}, ALEKSANDRA GRZANKA³, DARIUSZ GRZANKA¹, WALDEMAR PLACEK³

¹Chair and Department of Clinical Pathomorphology, *Collegium Medicum* in Bydgoszcz, Nicolaus Copernicus University in Toruń

²Chair and Department of Clinical Pathomorphology, Poznań University of Medical Sciences

³Chair and Clinic of Dermatology, Sexually Transmitted Diseases, and Immunodermatology, *Collegium Medicum* in Bydgoszcz, Nicolaus Copernicus University in Toruń

Here we present a case report of a patient with mycosis fungoides (MF). A short overview of the currently used clinical algorithm and diagnostic methods is presented. The authors also provide a comparison of other T-cell skin lymphomas. The currently recommended disease staging is given.

Key words: mycosis fungoides, diagnosis, classification.

Introduction

Mycosis fungoides (MF) is the most common type of cutaneous T-cell lymphoma (CTCL) and accounts for approximately 50% of all CTCL. The disease has a slowly progressive clinical course. Typically, MF starts as an indolent disease progressing from patch stage through confluent plaques to the development of skin tumours. Finally it evolves to a systemic form of the disease. In the majority of patients such progression takes years, and in some even decades. The incidence is correlated with patient's age. There is recognized male predisposition, as the disease was found be about 2 times more common in them compared to women [1]. Moreover, nowadays, population-based studies have shown increasing incidence of MF [2]. The cause of MF remains unknown. However, it has been proposed that chronic lymphocyte stimulation contributes to the development of MF. That is why the pathogenetic role of various chemicals as well as viruses (namely, HTLV-1 and HHV-8) and bacterial colonization of the skin have been investigated - unfortunately so far without success in identifying any agent as the cause [3-6].

The diagnosis of MF is based on the medical history of lesions, clinical findings and confirmation by histopathological examination of the skin biopsy.

However, in some cases multiple skin biopsies might be required. Sometimes a second expert opinion with a "second-look diagnosis" is crucial, and review by an experienced pathologist is necessary to confirm the diagnosis. The recommended diagnostic schemes require histological examination extended by immunohistochemistry for immunophenotyping of neoplastic cells. Recently there was introduced preferable T-cell receptor gene analysis which should be carried out in all patients on tissue samples. After decades of discussion on standard procedures that should be used in cases of MF, lately there was introduced the WHO-EORTC classification based on a combination of clinical and histological including immunophenotypical features/criteria (Table I) [1].

Case report

A 60-year-old male patient was admitted to hospital with skin lesions on the lumbar area, abdomen, and right groin. Physical examination performed at admission revealed patch and plaque lesions (Fig. 1 and 2); the patient had found them about 3 months ago. No other pathology or lymph node enlargement was found. Basic laboratory analysis of blood samples done at admission revealed no abnormality. The patient's history revealed that Table I. WHO-EORTC classification of cutaneous lymphomas with primary cutaneous manifestations [adopted from 1]

CUTANEOUS T-CELL AND NK-CELL LYMPHOMAS
Mycosis fungoides
MF variants and subtypes
Folliculotropic MF
Pagetoid reticulosis
Granulomatous slack skin
Sézary syndrome
Adult T-cell leukaemia/lymphoma
Primary cutaneous CD30+ lymphoproliferative disorders
Primary cutaneous anaplastic large cell lymphoma
Lymphomatoid papulosis
Subcutaneous panniculitis-like T-cell lymphoma
Extranodal NK/T-cell lymphoma, nasal type
Primary cutaneous peripheral T-cell lymphoma, unspecified
Primary cutaneous aggressive epidermotropic CD8+ T-cell lymphoma (provisional)
Cutaneous γ/δ T-cell lymphoma (provisional)
Primary cutaneous CD4+ small/medium-sized pleomorphic T-cell lymphoma (provisional)
Cutaneous B-cell lymphomas
Primary cutaneous marginal zone B-cell lymphoma
Primary cutaneous follicle centre lymphoma
Primary cutaneous diffuse large B-cell lymphoma, leg type
Primary cutaneous diffuse large B-cell lymphoma, other intravascular large B-cell lymphoma
Precursor haematological neoplasm
CD4+/CD56+ haematodermic neoplasm (blastic NK-cell lymphoma)

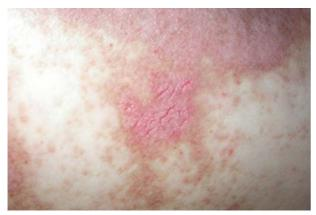

Fig. 1. Gross finding on the skin of the patient with mycosis fungoides. Patch lesions with excoriation

the first skin lesions were noticed some years ago. Such lesions were described as polycyclic, deep pink or erythematous patches, which appeared on the arms and abdomen and were accompanied by severe itching. The patient was using skin locally administered steroids and after such therapy transient improvement was achieved. Also, it was noticed that the lesions would usually spontaneously disappear in the summer period. Skin abnormalities

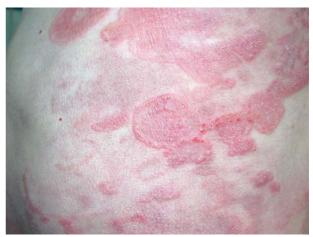

Fig. 2. Example of macroscopic presentation of skin lesion in patient with mycosis fungoides. Typical plaques on the abdomen

consistent with patch lesions first appeared 6 years ago. Medical history revealed that the patient suffered only from childhood diseases, but not any dermatological ones. He was employed for 20 years in a chemical factory and worked with epoxide resins. At present he is being continuously treated for hypertension. No other symptoms or any

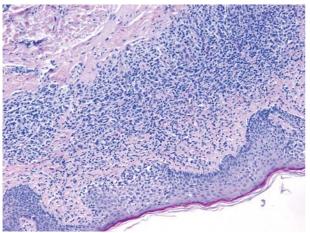

Fig. 3. Skin biopsy with very intensive lymphocytic cells infiltrate. They are found in the dermis as well as single cells within the epidermis. HE, primary magnification $20 \times$

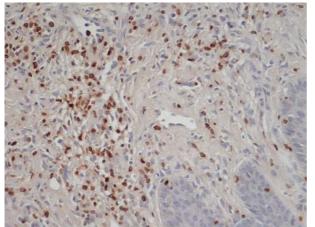

Fig. 5. The cells are mainly CD4 positive. Immunohistochemistry, ABC method with DAB as chromogen. Primary magnification $20 \times$

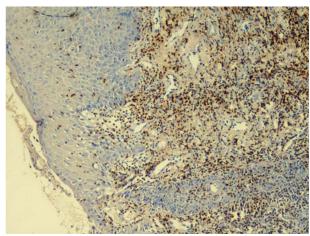

Fig. 4. Infiltrating skin cells almost exclusively of T lymphocyte infiltrate. Immunohistochemistry for CD3 antigen, ABC method with DAB as chromogen. Primary magnification $20 \times$

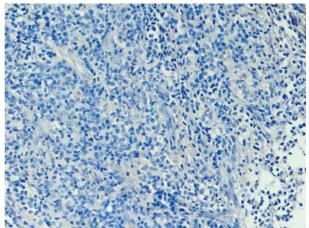

Fig. 6. In the skin lesion there were almost no B lymphocytes. Immunohistochemistry for CD20 antigen, ABC method with DAB as chromogen. Primary magnification $20\times$

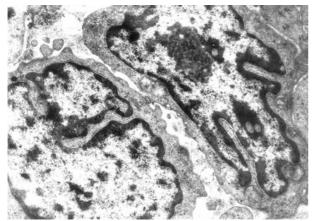

Fig. 7. Two lymphocytes from skin infiltrate in patient with mycosis fungoides. The nuclear membrane is rather convoluted. The chromatin is condensed mainly beneath the nuclear membrane. The cytoplasm forms a rather thin rim. Electron micrograph. Primary magnification 12 000×

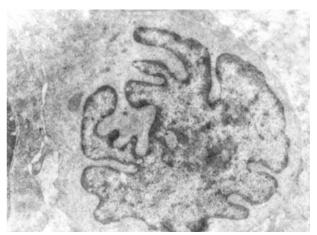

Fig. 8. The so-called cerebriform nucleus of the neoplastic cell in mycosis fungoides. Electron micrograph. Primary magnification $12\ 000 \times$

malfunction of body organs were found. The family history for the occurrence of neoplastic diseases was negative.

After clinical discussion, a skin sample involving part of an erythematous patch was taken for further histological studies. After routine processing, in the haematoxylin and eosin staining a very intensive infiltrate of mononuclear cells was seen. It was found mainly in the subepithelial area. However, focally mononuclear cells with lymphocyte appearance were found within the basal layer of epidermis (Fig. 3). Immunohistochemical studies were done. The cells were found to be T cells with CD3+ and CD4+ phenotype (Fig. 4 and 5). There were also scattered single CD3 + CD8 + T cells. In the infiltrate only a few cells were of B lymphocyte phenotype (Fig. 6). Under higher magnification the lymphocytes were found to be larger than normal lymphocytes and they had hyperconvoluted nuclei known as cerebriform. This last feature was even more clearly visible in samples processed for electron microscopy (Fig. 7 and 8). The histological features as well as clinical data were consistent with a diagnosis of MF. After diagnosis proper treatment was introduced. The patient is still in clinical observation.

Mycosis fungoides overview and diagnostic recommendations

Mycosis fungoides is characterized by an indolent course. The disease usually has a long-term progression that might last for years from the first patch lesions through the infiltrative stage and might end with tumours. In some cases, such progression takes even decades. The beginning of the disease and its first stage could be related to diagnostic difficulties as the skin lesions present in a non-characteristic way. Namely they might mimic other diseases such as psoriasis, parapsoriasis en plaque, eczema, and atopic dermatitis. In all aforementioned conditions one can observe patch lesions on patients' skin. There were even published reports that parapsoriasis en plaque could precede MF development. In the classical case of MF, the first skin lesions are found on the buttocks and sunprotected body parts. In the second stage, the infiltrative changes are seen within patch lesions and outside of them in normally appearing skin. The lesions start to expand peripherally or forming round or oval foci. In the last tumour stage there are simultaneously patch, plaque and tumour lesions with ulceration. The average time of transition from stage I to III is around 12 years. Characteristically, skin lesions are accompanied by intensive itching [7]. In advanced stages the disease might involve lymph nodes and internal organs as well. If there are present isolated tumours which were not preceded by a patch or plaque, other types of T-cell lymphomas should be taken into consideration [1]. Besides the classical MF there have also been described several other clinical and histological variants. Some of them, such as bullosus, hyper- and hypopigmented variants, have a similar clinical course as the classical variant and are placed in one group. On the other hand, folliculotropic MF, pagetoid reticulosis and granulomatous slack skin are characterized by distinct clinical course and dissimilar histological presentation, which is why they are discussed as separate entities [8].

According to present recommendations of the WHO-EORTC classification, the diagnosis of skin lymphomas includes immunohistochemical studies as well as molecular techniques.

Histopathological diagnosis

In the tissue samples of the early patch stage, the features of light microscopic study include superficial or band-like infiltration composed mainly of lymphocytes and histiocytes. Sporadically there are observed small and medium-sized atypical cells with characteristic hyperchromatic nuclei with nuclear membrane invaginations. Such nuclei are known as cerebriform. Such cells, in the early stage of disease, are limited to the epidermis. They are found generally as single cells, mainly in the basal layer [9]. In typical cases of the infiltrative stage, the epidermotropism is more extensive. For this stage there have been described characteristic Pautrier's microabscesses. They are intra-epidermal accumulations of atypical lymphocytes, found mainly within the granular layer or just beneath it. Unfortunately they could be found only in limited cases [10]. Then with the disease progression, in the tumour stage, the skin infiltrate becomes more and epidermotropism dispersed disappears. However, the number of neoplastic cells increases, and cells become larger. All cells from small to large ones contain cerebriform nuclei. And in blastic cells even nucleoli are visible [11]. Classically, a band-like infiltrate involving the papillary dermis is found. These consist of small, medium and some large mononuclear cells with hyperchromatic, cerebriform nuclei without spongiosis.

Immunohistochemical studies

Using classical immunophenotyping, the malignant cells are described as CD3+, CD4+, CD7- (neg.), CD8- (neg.), and CD45RO+ with CD4 : CD8 ratio 10 : 1. In rare cases there have also been described MF patients with lymphocytes of CD4- (neg.) and CD8+. A very helpful feature in MF diagnosis is presence of lymphocytes with loss of

DISEASE	CELL PHENOTYPE
mycosis fungoides	CD3+, CD4+, CD45RO+, CD8–, CD30– CD3+, CD4–, CD8+ (rarely),
	CD2-, CD3-, CD5-, CD7- (loss of pan-T antigens)
mycosis fungoides	CD3+, CD4+, CD45RO+, CD8-, CD30+/-
folliculotropic variant	
pagetoid reticulosis	CD3+, CD4+, CD8-
	CD3+, CD4-, CD8+
	CD30+/-
granulomatous slack skin	CD3+, CD4+, CD8-
Sézary syndrome	CD3+, CD4+, CD8-, CD30-
	CD7-, CD26-
T-cell leukaemia	CD3+, CD4+, CD8-, CD25+
primary cutaneous large	CD4+, CD8-,CD2+/-, CD3+/-, CD5+/-, CD30+
CD30+ cell skin lymphoma	
lymphomatoid papulosis	type A and C: CD4+, CD8-CD2+/-, CD3+/-, CD5+/- CD30+
_	type B: CD3+, CD4+, CD8–, CD30–
subcutaneous panniculitis-like	CD3+, CD4+, CD8–,
T-cell lymphoma (SPTL)	CD30+, CD56+ (rarely)
NK/T-cell lymphoma, nasal type	CD3-, CD2+, CD56+

Table II. T cells/lymphocytes phenotype in T-cell lymphoma [adopted from 1]

pan-T antigens, e.g. CD2- (neg.), CD3- (neg.), CD5- (neg.) and CD7- (neg.). It is especially well visible in cerebriform cells. In some cases there is observed transformation into large T-cell lymphoma with CD30 positive cells [12-16]. A detailed description of T-cell CD profiles in MF and other lymphomas is presented in Table II [1]. Neoplastic cells circulating in blood in Sézary syndrome are missing surface molecules such as CD7 and CD26. If in the skin infiltrates the major population consists of cells CD3+, CD4-, and CD8+, the differential diagnosis with actinic reticuloid should be taken into consideration [17-19]. As in some cases the transformation into anaplastic lymphoma is observed, it should be taken into consideration that in large cell anaplastic skin lymphoma neoplastic cells are also CD4+. Additionally, there is presence or loss of some surface antigens such as CD2, CD5 and CD3. This is accompanied by strong expression of cytotoxic proteins, namely: granzyme B, TIA-1, and perforins [20, 21]. In this group in 5% of cases, tumour cells might have the phenotype of CD8+ cells. To confirm the diagnosis of anaplastic lymphoma at least 75% expression of CD30 is required [22]. However, in contrast to systemic CD30 positive lymphoma, in skin lymphomas positive expression of CLA (cutaneous lymphocyte antigen) is found. Additionally, in the latter group no epithelial membrane antigen (EMA) or anaplastic lymphoma kinase (ALK) is observed. Some authors have also pointed out that large cells similar to those found in Hodgkin disease, in skin lymphomas are missing CD15 (which is a marker for Reed-Sternberg cells). Yet, some recently published data proved that in rare cases in large cells CD56 expression could be found. But so far, no influence of such co-expression on prognosis has been found [23-26].

Molecular studies

Development of molecular diagnostic procedures allowed for adaptation of polymerase-chain reaction (PCR) use in diagnosis of T-cell lymphomas. This technique makes use of the fact that T cells have on their surface receptors called TCR. They are responsible for the ability of T cells to recognize different antigens. The genes for proteins involved in formation of TCR are located on chromosome 7 ($\alpha\gamma$ chains) and chromosome 14 ($\beta\delta$ chains). In a healthy patient at the molecular level rearrangement of different regions of TCR occurs. In lymphomas it was proved that the cells are a monoclonal proliferation of one cell lineage, so all cells express the same TCR gene rearrangement, which is the diagnostic finding in the majority of skin lymphomas. The diagnosis of monoclonality is extremely useful in early stages of lymphomas and in clinically questionable cases, as even with a low number of cells monoclonality can be confirmed.

Ultrastructural studies

Sézary cells (mycosis cells, Lutzner cells) are atypical lymphocytes with distinctive nuclei. In those cells the nuclear membrane is convoluted in

T ₁						
	Limited patches [*] , papules, and/or plaques [†] covering $< 10\%$ of the skin surface. May further stratify into T _{1a} (patch only) vs. T _{1b} (plaque \pm patch).					
T ₂	Patches, papules or plaques covering $\geq 10\%$ of the skin surface. May further stratify into T _{2a} (patch or vs. T _{2b} (plaque \pm patch).					
T ₃	One or more tumours [‡] (≥1 cm diameter)					
T_4	Confluence of erythema covering $\geq 80\%$ body surface area					
Node						
N ₀	No clinically abnormal peripheral lymph nodes [§] ; biopsy not required					
N ₁	Clinically abnormal peripheral lymph nodes; histopathology Dutch grade 1 or NCI LN_{0-2}					
N _{1a}	Clone negative [#]					
N _{1b}	Clone positive [#]					
N ₂	Clinically abnormal peripheral lymph nodes; histopathology Dutch grade 2 or NCI LN ₃					
N _{2a}	Clone negative [#]					
N _{2b}	Clone positive [#]					
N ₃	Clinically abnormal peripheral lymph nodes; histopathology Dutch grades 3-4 or NCI LN ₄ ; clone positive negative					
N _x	Clinically abnormal peripheral lymph nodes; no histological confirmation					
Viscera	1					
M ₀	No visceral organ involvement					
M ₁	Visceral involvement (must have pathology confirmation [®] and organ involved should be specified)					
Blood						
B ₀	Absence of significant blood involvement: ≤ 5% of peripheral blood lymphocytes are atypical (Sézary) cells					
B _{10a}	Clone negative [#]					
B0b	Clone positive#					
B ₁	Low blood tumour burden: $> 5\%$ of peripheral blood lymphocytes are atypical (Sézary) cells but the criteria of B2 are not met					
B _{1a}	Clone negative#					
B _{1b}	Clone positive#					
B ₂	High blood tumour burden: $\geq 1000 \ \mu$ l Sézary cells with positive clone [#]					

Table III. ISCL/EORTC revision to the classification of mycosis fungoides and Sézary syndrome [for details see 28]

* For skin, plaque indicates any size skin lesion that is elevated or indurated. Presence or absence of scale, crusting, and/or poikiloderma should be noted. Histological features such as folliculotropism or large-cell transformation (> 25% large cells), CD30+ or CD30-, and clinical features such as ulceration are important to document.

^aFor viscera, splen and liver may be diagnosed by imaging criteria.

For blood, Sézary cells are defined as lymphocytes with byperconvoluted cerebriform nuclei. If Sézary cells are not able to be used to determine tumour burden for B2, then one of the following modified ISCL criteria along with a positive clonal rearrangement of the TCR may be used instead: (1) expanded CD4+ or CD3+ cells with CD4/CD8 ratio of 10 or more, (2) expanded CD4+ cells with abnormal immunophenotype including loss of CD7 or CD26. *A T-cell clone is defined by PCR or Southern blot analysis of the T-cell receptor gene.

a complicated way, giving an impression of so-called cerebriform nuclei. Cells typical for T-cell lymphoma with cerebriform nuclei have been found in skin samples as well as in peripheral blood. Their name comes from one of the scientists who described them. In 1938 Sézary and Bouvrain published a leukaemic case of MF with giant atypical cells. Nowadays, this type of disease is known as Sézary syndrome. In 1968 Lutzner and Jordan studied Sézary cells with the electron microscope and described their ultrastructure [27]. Using the parameter of their diameter they selected three types of such cells, namely: small cells with diameter below 12 microns, large cells with diameter above 12 microns, and very large cells with diameter greater than 15 microns. The nucleus of such cells usually occupies up to 80% of the cell area. It has

	Т	Ν	Μ	В	
IA	1	0	0	0.1	
IB	2	0	0	0.1	
II	1.2	1.2	0	0.1	
IIB	3	0-2	0	0.1	
III	4	0-2	0	0.1	
IIIA	4	0-2	0	0	
IIIB	4	0-2	0	1	
IVA1	1-4	0-2	0	2	
IVA2	1-4	3	0	0-2	
IVB	1-4	0-3	1	0-2	

Table IV. ISCL/EORTC revision to the staging of mycosis fungoides and Sézary syndrome [recommendation presented in 28]

a distinct shape, from fairly convoluted to cerebriform. The chromatin is condensed and localized in accumulations beneath the nuclear membrane. Sometimes nucleoli are visible, too. The cell cytoplasm is usually visible as a thin rim around the nucleus. In the cell cytoplasm there can be observed mitochondria placed close to the endoplasmic reticulum, some polysomes and wavy filaments. Although electron microscopy is a very detailed diagnostic technique, due to the rather complicated procedure and high costs it is used rarely now.

Diagnostic algorithm

Diagnosis and treatment of primary skin lymphomas is an interdisciplinary issue. For proper patient management it should include a team

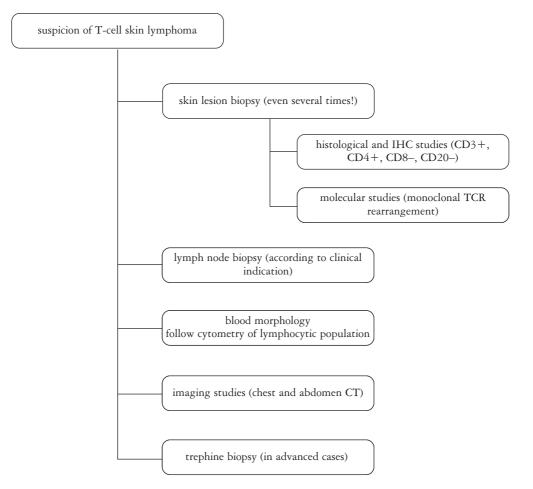

Fig. 9. Schematic presentation of clinical management of patients in diagnosis of mycosis fungoides

composed of a dermatologist, pathologist, oncologist, radiologist, and haematologists. The therapeutic approach in skin lymphomas is based on histological diagnosis and disease stage evaluated according to TNMB classification. A detailed description of currently used classifications is presented in Tables III and IV [28].

Concluding this short review, we would like to make readers aware of the possible diagnosis of MF, which in some cases might cause certain clinical and pathological diagnostic problems. For better cooperation between clinicians and pathologists, in Fig. 9 we propose a scheme that could be helpful in management of a MF case.

References

- 1. Willemze R, Jaffe ES, Burg G, et al. WHO-EORTC classification for cutaneous lymphomas. Blood 2005; 105: 3768-3785.
- Saunes M, Nilsen TIL, Johannesen TB. Incidence of primary cutaneous T-cell lymphoma in Norway. Br J Dermatol 2009; 160: 376-379.
- 3. Wood GS, Schaffer JM, Boni R, et al. No evidence of HTLV-I proviral integration in lymphoproliferative disorders associated with cutaneous T-cell lymphoma. Am J Pathol 1997; 150: 667-673.
- Whittemore AS, Holly EA, Lee IM, et al. Mycosis fungoides in relation to environmental exposures and immune response: a case-control study. J Natl Cancer Inst 1989; 81: 1560-1567.
- 5. Pawson R, Catovsky D, Schulz TF. Lack of evidence of HHV-8 in mature T-cell lymphoproliferative disorders. Lancet 1996; 348: 1450-1451.
- Jackow CM, Cather JC, Hearne V, et al. Association of erythrodermic cutaneous T-cell lymphoma, superantigenpositive Staphylococcus aureus, and oligoclonal T-cell receptor V beta gene expansion. Blood 1997; 89: 32-40.
- van Doorn R, Van Haselen CW, van Voorst Vader PC, et al. Mycosis fungoides: disease evolution and prognosis of 309 Dutch patients. Arch Dermatol 2000; 136: 504-510.
- Vergier B, Beylot-Barry M, Beylot C, et al. Pilotropic cutaneous T-cell lymphoma without mucinosis. A variant of mycosis fungoides? French Study Group of Cutaneous Lymphomas. Arch Dermatol 1996; 132: 683-687.
- 9. Smoller BR, Santucci M, Wood GS, Whittaker SJ. Histopathology and genetics of cutaneous T-cell lymphoma. Hematol Oncol Clin North Am 2003; 17: 1277-1311.
- Nickoloff BJ. Light-microscopic assessment of 100 patients with patch/plaque-stage mycosis fungoides. Am J Dermatopathol 1988; 10: 469-477.
- Diamandidou E, Colome-Grimmer M, Fayad L, Duvic M, Kurzrock R. Transformation of mycosis fungoides/Sezary syndrome: clinical characteristics and prognosis. Blood 1998; 92: 1150-1159.
- Agnarsson BA, Vonderheid EC, Kadin ME. Cutaneous T cell lymphoma with suppressor/cytotoxic (CD8) phenotype: identification of rapidly progressive and chronic subtypes. J Am Acad Dermatol 1990; 22: 569-577.
- Berti E, Tomasini D, Vermeer MH, et al. Primary cutaneous CD8-positive epidermotropic cytotoxic T cell lymphomas. A distinct clinicopathological entity with an aggressive clinical behavior. Am J Pathol 1999; 155: 483-492.
- Ralfkiaer E. Controversies and discussion on early diagnosis of cutaneous T-cell lymphoma. Phenotyping. Dermatol Clin 1994; 12: 329-334.
- Vermeer MH, Geelen FA, Kummer JA, Meijer CJ, Willemze R. Expression of cytotoxic proteins by neoplastic T cells in mycosis fungoides increases with progression from plaque stage to tumor stage disease. Am J Pathol 1999; 154: 1203-1210.
- Whittam LR, Calonje E, Orchard G, et al. CD8-positive juvenile onset mycosis fungoides: an immunohistochemical and genotypic analysis of six cases. Br J Dermatol 2000; 143: 1199-1204.

- 17. Sokolowska-Wojdylo M, Wenzel J, Gaffal E, et al. Absence of CD26 expression on skin-homing CLA+ CD4+ T lymphocytes in peripheral blood is a highly sensitive marker for early diagnosis and therapeutic monitoring of patients with Sézary syndrome. Clin Exp Dermatol 2005; 30: 702-706.
- Toonstra J, Henquet CJ, van Weelden H, et al. Actinic reticuloid. A clinical photobiologic, histopathologic, and follow-u study of 16 patients. J Am Acad Dermatol 1989; 21(2 Pt 1): 205-214.
- Vonderheid EC, Bernengo MG, Burg G, et al. Update on erythrodermic cutaneous T-cell lymphoma: report of the International Society for Cutaneous Lymphomas. J Am Acad Dermatol 2002; 46: 95-106.
- 20. Kaudewitz P, Stein H, Dallenbach F, et al. Primary and secondary cutaneous Ki-1+ (CD30+) anaplastic large cell lymphomas. Morphologic, immunohistologic, and clinicalcharacteristics. Am J Pathol 1989;135: 359-367.
- Kummer JA, Vermeer MH, Dukers D, et al. Most primary cutaneous CD30-positive lymphoproliferative disorders have a CD4-positive cytotoxic T-cell phenotype. J Invest Dermatol 1997; 109: 636-640.
- 22. Beljaards RC, Meijer CJ, Scheffer E, et al. Prognostic significance of CD30 (Ki-1/Ber-H2) expression in primary cutaneous large-cell lymphomas of T-cell origin. A clinicopathologic and immunohistochemical study in 20 patients. Am J Pathol 1989; 135: 1169-1178.
- 23. de Bruin PC, Beljaards RC, van Heerde P, et al. Differences in clinical behaviour and immunophenotype between primary cutaneous and primary nodal anaplastic large cell lymphoma of T-cell or null cell phenotype. Histopathology 1993; 23: 127-135.
- 24. DeCoteau JF, Butmarc JR, Kinney MC, Kadin ME. The t(2;5) chromosomal translocation is not a common feature of primary cutaneous CD30+ lymphoproliferative disorders: comparison with anaplastic large-cell lymphoma of nodal origin. Blood 1996; 87: 3437-3441.
- 25. Natkunam Y, Warnke RA, Haghighi B, et al. Co-expression of CD56 and CD30 in lymphomas with primary presentation in the skin: clinicopathologic, immunohistochemical and molecular analyses of seven cases. J Cutan Pathol 2000; 27: 392-399.
- 26. Willemze R, Kerl H, Sterry W, et al. EORTC classification for primary cutaneous lymphomas: a proposal from the Cutaneous Lymphoma Study Group of the European Organization for Research and Treatment of Cancer. Blood 1997; 90: 354-371.
- Lutzner MA, Hobbs JW, Horvath P. Ultrastructure of abnormal cells in Sezary syndrome, mycosis fungoides, and parapsoriasis en plaque. Arch Dermatol 1971; 103: 375-386.
- 28. Olsen E, Vonderheid E, Pimpinelli N, et al Revisions to the staging and classification of mycosis fungoides and Sezary syndrome: a proposal of the International Society for Cutaneous Lymphomas (ISCL) and the cutaneous lymphoma task force of the European Organization of Research and Treatment of Cancer (EORTC). Blood 2007; 110: 1713-1722.

Address for correspondence

Andrzej Marszałek MD, PhD Department of Clinical Pathomorphology *Collegium Medicum* in Bydgoszcz, Nicolaus Copernicus University ul. Skłodowskiej-Curie 9 85-094 Bydgoszcz phone +48 52 585 42 00 fax +48 52 585 40 49 e-mail: amars@ump.edu.pl