ORIGINAL PAPER

THE DIAGNOSIS OF CANCER IN THYROID FINE NEEDLE ASPIRATION BIOPSY. SURGERY, REPEAT BIOPSY OR SPECIMEN CONSULTATION?

Agata Stanek-Widera, Magdalena Biskup-Frużyńska, Ewa Zembala-Nożyńska, Mirosław Śnietura, Dariusz Lange

Tumor Pathology Department, Maria Sklodowska-Curie Memorial Cancer Centre and Institute of Oncology, Gliwice Branch

Fine needle aspiration biopsy (FNA) is the only diagnostic method that allows a preoperative diagnosis of thyroid carcinoma. An unequivocal diagnosis of a malignant change is achievable only in cases in which all cytological criteria of carcinoma are met. The aim of the study was to evaluate the necessity of repeat thyroid FNA in patients with papillary thyroid carcinoma verified on consultative examination (CE).

We analyzed cytology reports of thyroid FNA and CE that resulted in the diagnosis of papillary carcinoma. Evaluation of the correlation of the cytological diagnosis with the histopathology report was based on data obtained after the surgery. Between 2010 and 2015 in the Institute of Oncology (IO) there were 184 cancers diagnosed on CE or in thyroid FNA performed primarily in IO. Additionally, 74 patients were subjected to repeat biopsy after confirmation of cancer in CE. Histopathological diagnosis of cancer was obtained in 62 (100%) cases that were doubly confirmed with cytological examination. The remaining 12 patients were operated on outside the institute. From 110 FNA primarily performed in the IO, histopathological verification was achievable in 92 cases, from which 92 (100%) provided a confirmation of cancer, and the remaining 18 patients were operated on outside the institute.

High (100%) specificity of cancer diagnosis in FNA established primarily and verified on CE (second independent assessment) indicates that repeat FNA in order to confirm the diagnosis is unnecessary.

Key words: thyroid nodule, thyroid cancer, biopsy, fine-needle.

Introduction

The routine use of fine needle aspiration (FNA), a diagnostic technique introduced in 1960 in Sweden and further developed in the USA, and the progress of imaging methods have resulted in a decrease of unnecessary surgical interventions in benign lesions and an increase in detection of thyroid neoplasms [1, 2, 3, 4, 5, 6, 7].

In 2007 the implementation of the Bethesda System for Reporting Thyroid Cytopathology (BSRTC), which classifies the cytopathological reports into 6 categories, clearly divided the thyroid lesions verified in FNA into groups in which the surgical intervention is either inadmissible, possible, recommended or necessary [5, 8, 9].

This is all the more significant as 3% to 7% of thyroid nodules are malignant and the only method

Table I. Comparison of the risk of malignancy of the NCI Bethesda System for Reporting Thyroid Cytopathology diagnostic categories and the risk of malignancy proposed in Polish guidelines (on the basis of [5], with minor modifications)

BSRTC CATEGORY	ROM IN BSRTC (%)	ROM IN POLISH GUIDELINES (%)
I – non-diagnostic	1-4	5-10
II – benign	0-3	< 1
III – FLUS	5- 15	~5
IV – SFN	15-30	5-20
V – SM	60-75	30-50
VI – malignant	97-99	95-100

BSRTC – Bethesda System for Reporting Thyroid Cytopathology; ROM – risk of malignancy; FLUS – follicular lesion of undetermined significance; SFN – suspicious for follicular neoplasm; SM – suspicious for malignancy

that allows a preoperative (PO) qualification for the concrete malignancy risk group is FNA. The report of "malignancy" – diagnostic category VI (DC VI) of BSRTC – carries the risk of malignancy of 97-99% (95-100% in Polish guidelines), and, what is equally important, most of these lesions are papillary thyroid carcinomas (PTC) (Table I) [1, 5, 8, 10, 11, 12, 13]. The number of PTC variants (WHO classification) and changes that mimic PTC in cytology cause the need of preoperative confirmation of cytological diagnosis of papillary carcinoma by another pathologist. Repeating the FNA unnecessarily prolongs the diagnostic process by causing irrelevant doubts when the result of the second FNA is different than DC VI.

The aim of the study was to evaluate the necessity of repeat thyroid fine needle aspiration in patients

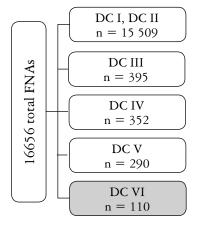

Fig. 1. Proportion of particular diagnostic categories in the study group

with papillary thyroid carcinoma verified on consultative examination.

Material and methods

The analyzed material consisted of cytological reports of thyroid carcinoma diagnosed in FNA and consultative examinations (CEs) performed in the Department of Tumor Pathology of Maria Sklodowska-Curie Memorial Cancer Center and Institute of Oncology, Gliwice Branch. The research concerned the period from January 2010, when the Bethesda System for Reporting Thyroid Cytopathology (BSRTC) was implemented in Poland, to April 2015. FNAs performed at the study institution were performed in 2-person teams of a pathologist and radiologist, under ultrasound guidance. The material was obtained by 25-gauge needles. The smears were fixed in 95% alcohol and stained with hematoxylin-eosin (HE). Each case consisted of at least two smears (more specimens were taken if there was scanty material). The material remaining in the aspiration needle was collected for molecular analysis. Each test contained a description of the site of the biopsy with the size of the nodule and ultrasound photography. Our material included 16 656 FNAs in which there were 110 cases of papillary carcinoma (DC VI) (Fig. 1).

Histopathological verification was available in 92 cases; the remaining patients were operated on in other institutions. Additionally, we analyzed 74 cytological CEs. The CEs (from 2 to 4 smears stained with HE) consisted of primary papillary carcinoma diagnosis and the description of the site of the lesion. In all 74 consulted cases, after the confirmation of the diagnosis, repeat biopsy was performed for a molecular test and another evaluation. In this group, histopathological follow-up was obtainable in 62 cases, while 12 patients were lost from observation.

Based on data collected after the surgical resection performed in our institution, the cytohistologic correlation was evaluated.

Results

One hundred eighty-four cytological diagnoses of thyroid malignancy were made from 2010 to 2015 in the Department of Tumor Pathology of the Institute of Oncology (IO), either in FNA performed in IO or on CE.

For 110 FNAs performed in IO, histopathological (HP) verification was accessible in 92 cases, from which in 92 (100%) cases a malignancy was confirmed. The remaining 18 patients were treated surgically in other institutions. From 92 malignant neoplasms, papillary thyroid carcinoma (PTC) comprised 83.7%. Among 77 PTC we obtained 57 reports of the classical (CVPTC) and 20 reports of the

follicular variant of PTC (FVPTC), including 1 report of non-invasive follicular variant of papillary thyroid carcinoma (NI-FVPTC).

On CE, the diagnosis of PTC was confirmed in 100% of cases. Repeat FNA supported the primary and consultative diagnosis in 100%. Histopathological examination confirmed the diagnosis of PTC in 62 cases (100%), including 32 FVPTC (1 NI-FVPTC). The remaining 12 patients were subjected to excision at another institution. Altogether in our analysis there were 138 PTC – 84 CVPTC, 52 FVPTC (2× NI-FVPTC), 1 Warthin-like variant of PTC and 1 diffuse sclerosing variant of PTC.

Discussion

Fine needle aspiration is invariably the best method of preoperative diagnostics and rational triage of patients to surgical treatment or observation [5, 14]. In the case of DC VI ("malignant" diagnosis), the recommended treatment is thyroidectomy. When the interpretation is provided by an experienced pathologist who strictly follows the diagnostic guidelines, the cytohistologic (CH) correlation of the DC VI with post-operative outcome is very high. If a biopsied nodule is malignant on cytological examination, then according to the BSRTC it is malignant in 97-99% of cases on final pathology. The CH correlation is the highest in this category. This opinion is shared by many researchers.

Mekel *et al.* retrospectively analyzed 1197 FNAs of patients operated on in the period 2002-2013. The CH correlation was assessed at 94%. In this study the PTC comprised 100% of malignancies [15].

A similar outcome was achieved by Lew et al., who obtained 97% confirmation of a malignant neoplasm in the histopathological report; PTC amounted to 92% (82% CVPTC and 18% FVPTC). The analyzed cases were consulted and classified according to the BSRTC [16]. A similar (98.7%) CH correlation was reported by Strickland et al. [17] Mittendorf et al. observed 100% CH correlation. For 622 FNAs there were 36 DC VI (6%) [18]. Albuja-Cruz et al. submitted a study in which all analyzed patients (1086 FNA) had histopathological verification (lobectomy or thyroidectomy). They received 199 DC VI reports for nodules smaller than 4 cm and 20 for nodules larger than 4 cm. Histopathological examination demonstrated 96% correlation for the "<4 cm" nodules and 100% correlation for the ">4 cm" nodules [19]. Kleiman et al. also proved that BSRTC categories are a satisfactory tool for assessment of the risk of malignancy of the biopsied nodules [20].

Our study is particularly noteworthy, because apart from the analysis of our own material, which revealed 100% CH correlation, we also evaluated the material from other institutions. Consultative examination of the FNA was not the end of the diagnos-

tic process. Each patient was subjected to a repeat FNA, which provided 100% compatibility with the primary diagnosis, and 100% compatibility with the post-operative material.

The correlation of FNA and HP reports is high in all publications concerning this matter, and all researchers present similar conclusions. Predictability of DC VI is very high, but mistakes are also likely to occur at this diagnostic stage. The recommendation for DC VI is thyroidectomy, but taking into account that the risk of malignancy is 97-99%, for every 100 thyroidectomies 1-3 are unnecessary. There is a much higher divergence between FNA and HP in the DC V and IV, and the results are even more confounding for DC III [21, 22, 23, 24, 25, 26, 27, 28].

As long as in the case of DC IV or V the risk of malignancy is at the level of 15-30% or 60-75%, respectively, so the premise is that there is no alternative to lobectomy and thorough examination of the whole material, the DC VI imposes instant radical management [5, 8]. The errors occurring at this stage of diagnostics result from a few factors. Pathologists who deal with the preoperative CE have enough experience, but sometimes the material is scanty or not well processed. In such cases we need to consider "taking a step back" from the DC VI diagnosis and report DC V, which will result in lobectomy.

Jang et al. analyzed cases which appeared malignant in cytology examination and proved benign on HP verification [29]. In the literature there are many descriptions of changes that may emerge in the thyroid gland as a result of multiple punctures, such as hemorrhage, vascular thrombosis, fibrosis, infarction, fibrinoid necrosis, cystic degeneration, vascular and capsular pseudoinvasion, angioinvasion and cellular atypia [30, 31, 32]. The damage caused in the thyroid gland due to FNAs repeated unnecessarily causes considerable difficulties in establishing the final diagnosis from the post-operative material [30, 33, 34, 35, 36].

Follicular variant of PTC is the second, after CVPTC, most common form of thyroid cancer. Special attention has recently been given to the encapsulated non-invasive follicular variant of papillary thyroid carcinoma: NI-FVPTC due to its indolent course. It is proposed to treat this tumor as an adenoma [14, 17, 37, 38, 39]. It is often difficult, though, to assess the capsular invasion if the patient had multiple biopsies and the capsule has features that cause difficulties in distinguishing between capsular damage and invasion. Treating NI-FVPTC as an adenoma, according to the researchers, reduces the risk of malignancy in all BSRTC categories, with the most considerable decline in DC V and VI, which may have an impact on the extent of the surgery [40, 41].

Altogether in our analysis there were 138 PTCs, including 84 CVPTCs and 52 FVPTCs (2× NI-FVPTC).

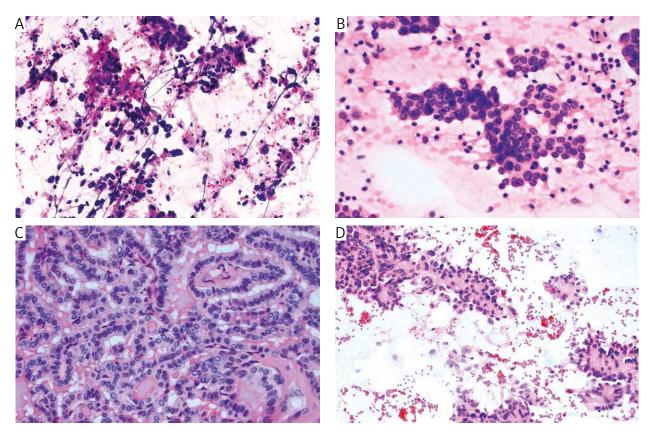

Fig. 2. A, B – examples of DC VI of the Bethesda system: A) microcellular carcinoma (metastatic); B) classical papillary thyroid carcinoma; C) typical histology of PTC and D) its manifestation in cytology of hyalinizing trabecular tumor (HTT) resembling PTC (staining HE)

Another important factor that affects FNA interpretation is the particular character of thyroid nodules. There are many mimics of PTC, such as chronic lymphocytic thyroiditis, benign papillary hyperplastic nodules or papillary hyperplasia in Graves' disease. Rare variants of PTC cannot be omitted: tall cell variant and oncocytic PTC [36, 40]. We believe that strict following of the guidelines of PTC diagnosis and adopting the rule that we do not diagnose PTC unless all its characteristic features are present in the cytology image minimizes the possibility of an error. However, there is a benign neoplasm that has the cytological characteristics of PTC – hyalinizing trabecular tumor (HTT). It is crucial to remember that if there is abundant material in the cytology smear (much more abundant than in PTC) and in every sheet of cells there are a few inclusions, we should always report DC V with the note that the tumor has to be differentiated between PTC and HTT (Fig. 2). Hyalinizing trabecular tumor is a benign lesion that does not require any treatment, but a lobectomy is necessary to make a definite diagnosis [36].

Bethesda System for Reporting Thyroid Cytopathology in the case of cytological diagnosis of papillary carcinoma is a perfect tool for predicting the HP diagnosis, but it is critical to remember about the abnormal images of the rare lesions [36, 39, 42].

Conclusions

High (100%) specificity of cancer diagnosis in FNA established primarily and verified on CE (second independent assessment) indicates that repeat FNA in order to confirm the diagnosis is unnecessary.

The authors declare no conflict of interest.

References

- 1. Mazeh H, Beglaibter N, Prus D, et al. Cytohistologic correlation of thyroid nodules. Am J Surg 2007; 194: 161-163.
- Faquin WC, Baloch ZW. Fine-needle aspiration of follicular patterned lesions of the thyroid: Diagnosis, management, and follow-up according to National Cancer Institute (NCI) recommendations. Diagn Cytopathol 2010; 38: 731-739.
- 3. Theoharis C, Adeniran AJ, Roman S, et al. The impact of implementing The Bethesda System for reporting of thyroid FNA at an academic center. Diagn Cytopathol 2013; 41: 858-863.
- Mondal SK, Sinha S, Basak B, et al. The Bethesda system for reporting thyroid fine needle aspirates: A cytologic study with histologic follow-up. J Cytol Indian Acad Cytol 2013; 30: 94-99.
- Cibas ES, Ali SZ. NCI Thyroid FNA State of the Science Conference The Bethesda System For Reporting Thyroid Cytopathology. Am J Clin Pathol 2009; 132: 658-665.
- Marchevsky AM, Walts AE, Bose S, et al. Evidence-based evaluation of the risks of malignancy predicted by thyroid fine-needle aspiration biopsies. Diagn Cytopathol 2010; 38: 252-259.

- 7. Dean DS, Gharib H. Fine-needle aspiration biopsy of the thyroid gland. In: De Groot LJ, Beck-Peccoz P, Chrousos G, et al. (eds.). Endotext. South Dartmouth (MA): MDText.com, Inc.; 2000.
- 8. Jarząb B, Sporny S, Lange D, et al.; Polish Endocrinology Society, Polish Thyroid Society, Polish Pathologic Society et al. [Diagnosis and treatment of thyroid cancer - Polish guidelines]. Endokrynol Pol 2010; 61: 518-568.
- 9. Baloch ZW, Cibas ES, Clark DP, et al. The National Cancer Institute Thyroid fine needle aspiration state of the science conference: a summation. CytoJournal 2008; 5: 6.
- 10. Bugalho MJ, Santos JR, Sobrinho L. Preoperative diagnosis of medullary thyroid carcinoma: fine needle aspiration cytology as compared with serum calcitonin measurement. J Surg Oncol 2005; 91: 56-60.
- 11. Yang J, Schnadig V, Logrono R, et al. Fine-needle aspiration of thyroid nodules: a study of 4703 patients with histologic and clinical correlations. Cancer 2007; 111: 306-315.
- 12. McHenry CR, Walfish PG, Rosen IB. Non-diagnostic fine needle aspiration biopsy: a dilemma in management of nodular thyroid disease. Am Surg 1993; 59: 415-419.
- 13. Gharib H, Goellner JR, Johnson DA. Fine-needle aspiration cytology of the thyroid. A 12-year experience with 11,000 biopsies. Clin Lab Med 1993; 13: 699-709.
- 14. Damiani D, Suciu V, Vielh P. Cytopathology of follicular cell nodules. Endocr Pathol 2015; 26: 286-290.
- 15. Mekel M, Gilshtein H, Al-Kurd A, et al. Negative fine-needle aspiration in patients with goiter: should we doubt it? World J Surg 2016; 40: 124-128.
- 16. Lew JI, Snyder RA, Sanchez YM, et al. Fine needle aspiration of the thyroid: correlation with final histopathology in a surgical series of 797 patients. J Am Coll Surg 2011; 213: 188-194.
- 17. Strickland KC, Howitt BE, Marqusee E, et al. The impact of noninvasive follicular variant of papillary thyroid carcinoma on rates of malignancy for fine-needle aspiration diagnostic categories. Thyroid 2015; 25: 987-992.
- 18. Mittendorf EA, Khiyami A, McHenry CR. When fine-needle aspiration biopsy cannot exclude papillary thyroid cancer: a therapeutic dilemma. Arch Surg 2006; 141: 961-966.
- 19. Albuja-Cruz MB, Goldfarb M, Gondek SS, et al. Reliability of fine-needle aspiration for thyroid nodules greater than or equal to 4 cm. J Surg Res 2013; 181: 6-10.
- 20. Kleiman DA, Beninato T, Soni A, et al. Does bethesda category predict aggressive features in malignant thyroid nodules? Ann Surg Oncol 2013; 20: 3484-3490.
- 21. Srbova L, Gabalec F, Ryska A, et al. Results of retrospective classification of thyroid FNAs according to the Bethesda system: would this have improved accuracy? Cytopathology 2015; 26: 231-237.
- 22. Chen JC, Pace SC, Chen BA, et al. Yield of repeat fine-needle aspiration biopsy and rate of malignancy in patients with atypia or follicular lesion of undetermined significance: the impact of the Bethesda System for Reporting Thyroid Cytopathology. Surgery 2012; 152: 1037-1044.
- 23. Broome JT, Cate F, Solorzano CC. Utilization and impact of repeat biopsy for follicular lesion/atypia of undetermined significance. World J Surg 2014; 38: 628-633.
- 24. Ho AS, Sarti EE, Jain KS, et al. Malignancy rate in thyroid nodules classified as Bethesda category III (AUS/FLUS). Thyroid 2014; 24: 832-839.
- 25. Harvey AM, Mody DR, Amrikachi M. Thyroid fine-needle aspiration reporting rates and outcomes before and after Bethesda implementation within a combined academic and community hospital system. Arch Pathol Lab Med 2013; 137: 1664-1668.
- 26. Shi Y, Ding X, Klein M, et al. Thyroid fine-needle aspiration with atypia of undetermined significance: a necessary or optional category? Cancer 2009; 117: 298-304.
- 27. Renshaw AA, Gould EW. Reducing indeterminate thyroid FNAs. Cancer Cytopathol 2015; 123: 237-243.

- 28. Kholová I, Ludvíková M. Thyroid atypia of undetermined significance or follicular lesion of undetermined significance: an indispensable Bethesda 2010 diagnostic category or waste garbage? Acta Cytol 2014; 58: 319-329.
- 29. Jang EK, Song DE, Gong G, et al. Positive cytology findings and a negative histological diagnosis of papillary thyroid carcinoma in the thyroid: is it a false-positive cytology or a disappearing tumor? Eur Thyroid J 2013; 2: 203-210.
- 30. Polyzos SA, Anastasilakis AD. Clinical complications following thyroid fine-needle biopsy: a systematic review. Clin Endocrinol (Oxf) 2009; 71: 157-165.
- 31. Hales MS, Hsu FS. Needle tract implantation of papillary carcinoma of the thyroid following aspiration biopsy. Acta Cytol 1990; 34: 801-804.
- 32. Ito Y, Tomoda C, Uruno T, et al. Needle tract implantation of papillary thyroid carcinoma after fine-needle aspiration biopsy. World J Surg 2005; 29: 1544-1549.
- 33. Ito Y, Asahi S, Matsuzuka F, et al. Needle tract implantation of follicular neoplasm after fine-needle aspiration biopsy: report of a case. Thyroid 2006; 16: 1059-1062.
- 34. Uchida N, Suda T, Inoue T, et al. Needle track dissemination of follicular thyroid carcinoma following fine-needle aspiration biopsy: report of a case. Surg Today 2007; 37: 34-37.
- 35. Xu B, Wang L, Tuttle RM, et al. Prognostic impact of extent of vascular invasion in low-grade encapsulated follicular cell-derived thyroid carcinomas: a clinicopathologic study of 278 cases. Hum Pathol 2015; 46: 1789-1798.
- 36. Baloch ZW, LiVolsi VA. Cytologic and architectural mimics of papillary thyroid carcinoma. Diagnostic challenges in fine-needle aspiration and surgical pathology specimens. Am J Clin Pathol 2006; 125 Suppl: S135-144.
- 37. Faquin WC, Wong LQ, Afrogheh AH, et al. Impact of reclassifying noninvasive follicular variant of papillary thyroid carcinoma on the risk of malignancy in The Bethesda System for Reporting Thyroid Cytopathology. Cancer Cytopathol 2016; 124: 181-187.
- 38. Rivera M, Tuttle RM, Patel S, et al. Encapsulated papillary thyroid carcinoma: a clinico-pathologic study of 106 cases with emphasis on its morphologic subtypes (histologic growth pattern). Thyroid 2009; 19: 119-127.
- 39. Yang J, Gong Y, Yan S, et al. Comparison of the clinicopathological behavior of the follicular variant of papillary thyroid carcinoma and classical papillary thyroid carcinoma: A systematic review and meta-analysis. Mol Clin Oncol 2015; 3: 753-764.
- 40. Englum BR, Pura J, Reed SD, et al. A bedside risk calculator to preoperatively distinguish follicular thyroid carcinoma from follicular variant of papillary thyroid carcinoma. World J Surg 2015; 39: 2928-2934.
- 41. Ganly I, Wang L, Tuttle RM, et al. Invasion rather than nuclear features correlates with outcome in encapsulated follicular tumors: further evidence for the reclassification of the encapsulated papillary thyroid carcinoma follicular variant. Hum Pathol 2015; 46: 657-664.
- 42. Giorgadze TA, Scognamiglio T, Yang GCH. Fine-needle aspiration cytology of the solid variant of papillary thyroid carcinoma: a study of 13 cases with clinical, histologic, and ultrasound correlations. Cancer Cytopathol 2015; 123: 71-81.

Address for correspondence

Miroslaw Śnietura MD PhD

Tumor Pathology Department Institute of Oncology, Wybrzeze Armii Krajowej 15 44-101 Gliwice, Poland

tel.: +48 32 278 94 00 Fax: +48 32 278 94 15

e-mail: mirek@snietura.net